



Pharyngeal (Branchial) Apparatus

Dr. Heba Kalbouneh DDS, MSc, DMD/PhD Professor of Anatomy and Histology

Bilaminar disc (2nd week)

EctodermMesodermEndoderm

Trilaminar disc (3rd week)

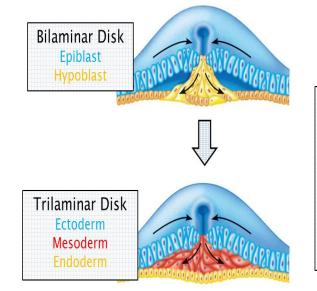

Fates of Epiblast Cells

- 1. *Migrate* to space between epiblast and hypoblast: form *Mesoderm.*
- 2. *Replace* hypoblast layer: form *Endoderm*.
 - 3. Stay put: form Ectoderm.

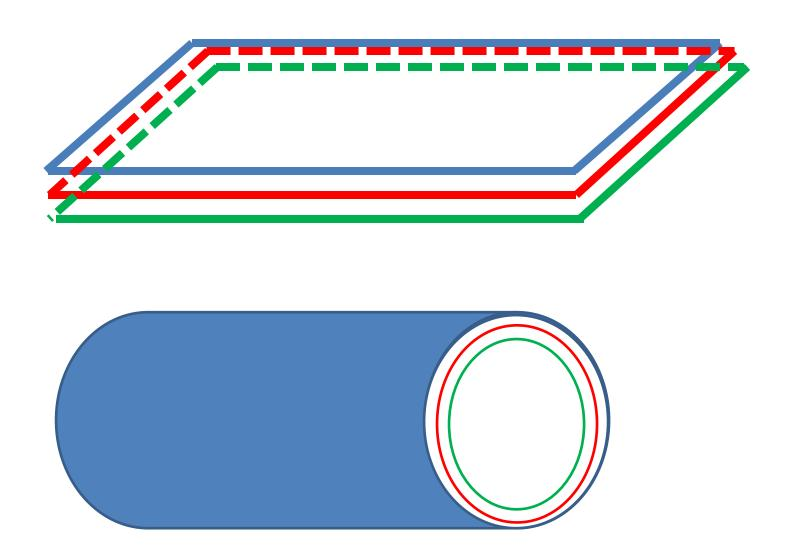

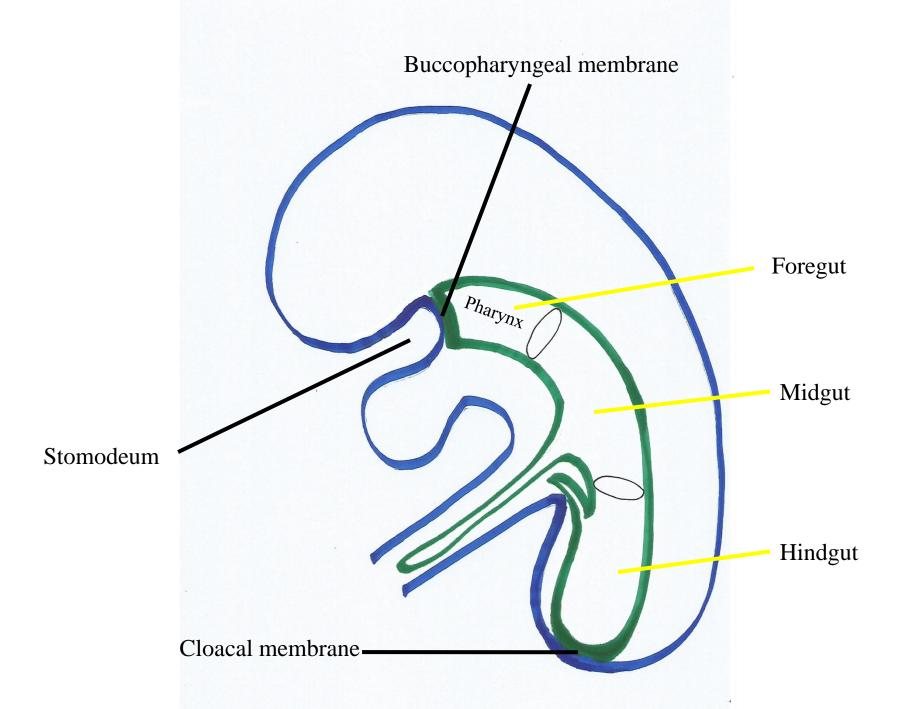

Pharynx/

Note that the ectoderm and endoderm are in direct contact with each other (no mesoderm in between) in only two places:

The buccopharyngeal membrane: cranially

The cloacal membrane: caudally

The buccopharyngeal membrane lies between stomodeum and the pharynx

The **stomodeum** is a depression between the forebrain bulge and the pericardium bulge

Stomodeum will form the nasal and oral cavities

By the fourth week, the buccopharyngeal membrane breaks down so that the stomodeum communicates with the foregut

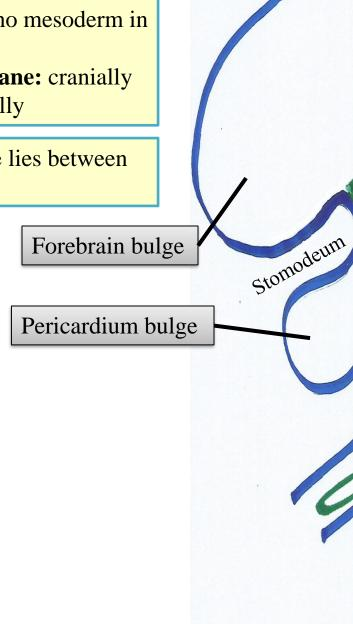

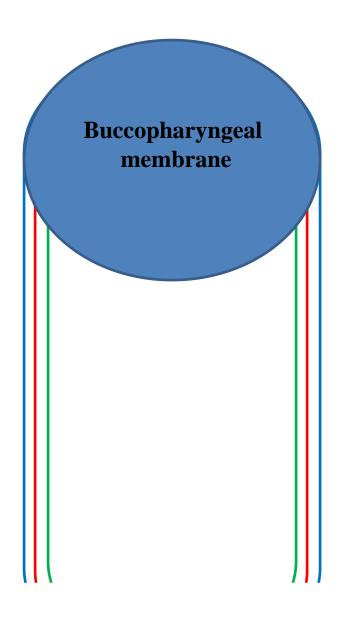

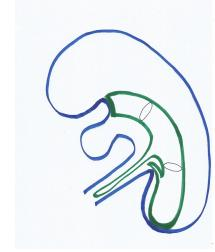

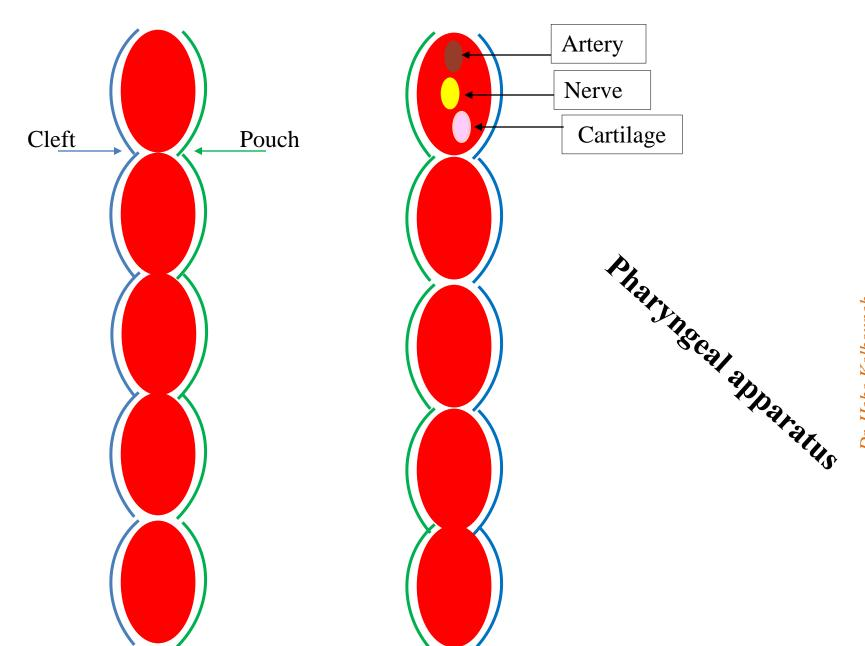

Pharyngeal (Branchial) Arches

- ✓ They are 6 mesodermal thickenings on both sides of pharynx
- ✓ They appear in the 4^{th} and 5^{th} weeks
- ✓ Arches are covered with ectoderm (externally) and lined with endoderm (internally)
- ✓ Arches are separated from each other by 4 clefts on outer surface which is covered with ectoderm
- ✓ Arches are separated from each other by 5 pouches on inner aspect (cavity of pharynx) which are lined with endoderm

Pharyngeal arches

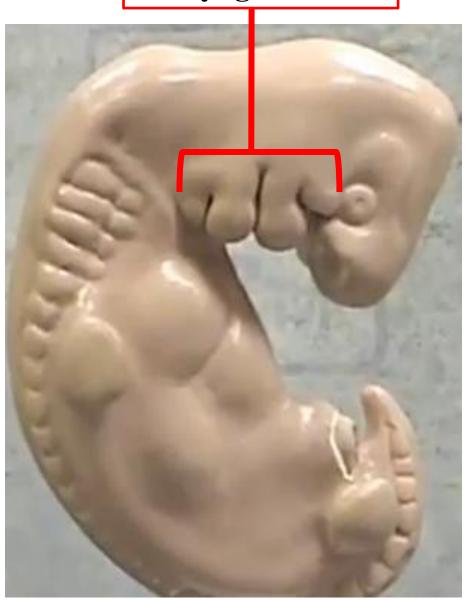

Pharyngeal arches Primordia of the eye Somites Forebrain bulge Pericardiam bulge Lower limb bud Upper limb bud

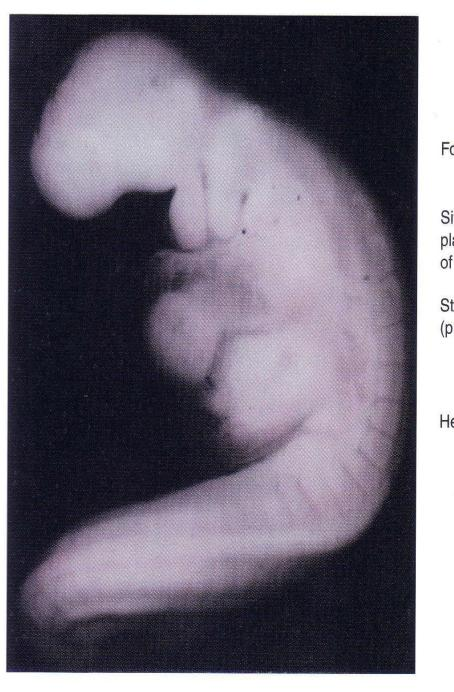

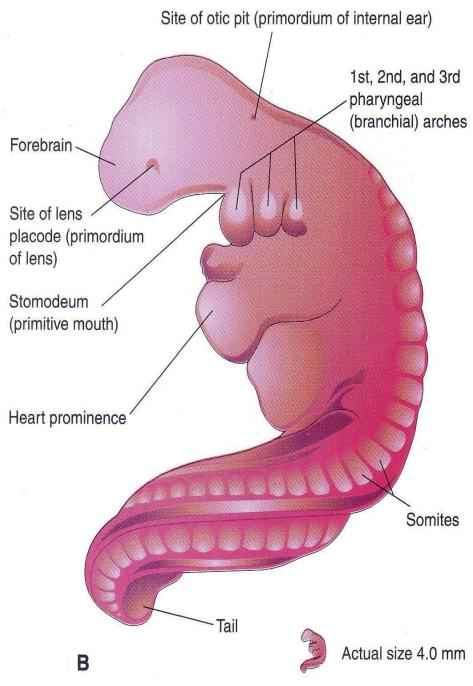

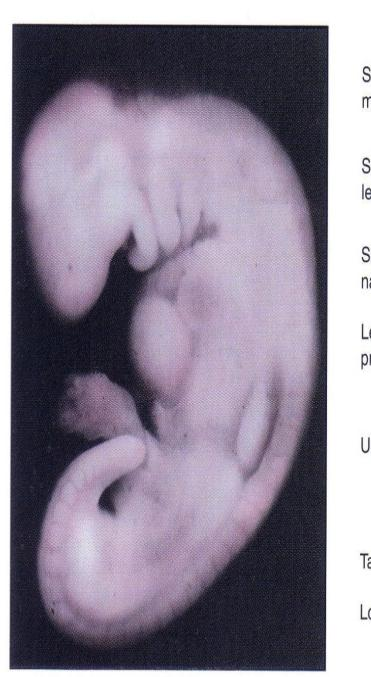

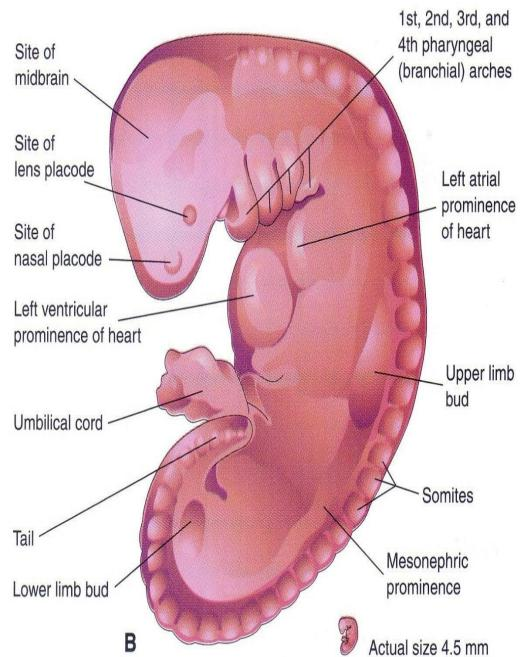

Why pharyngeal arches?

In human embryo, the arches form on the sides of the pharynx

Why branchial arches?

Pharyngeal arches resemble the gills of the fish in shape

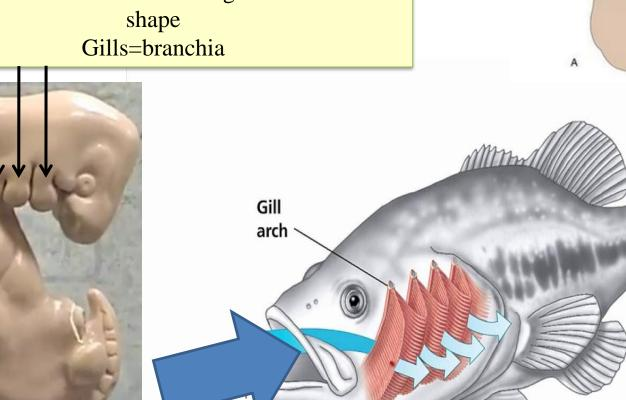

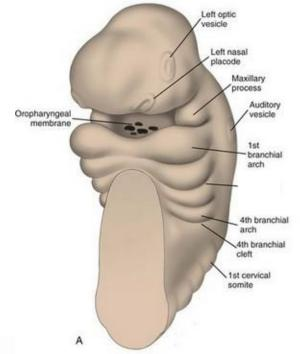

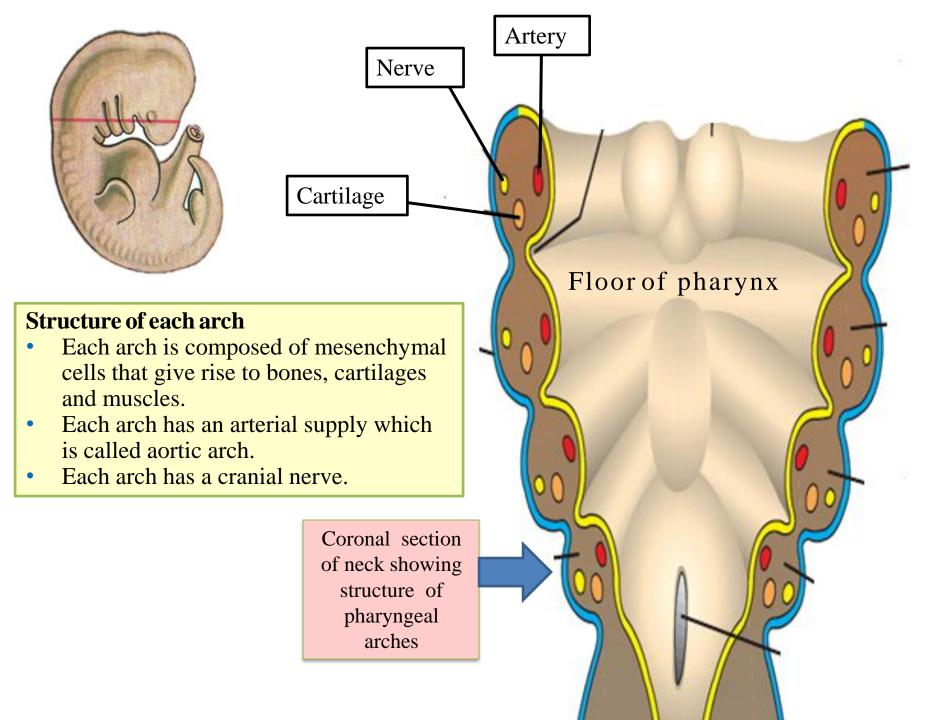

Nerve supply of pharyngeal arches

Mandibular & Maxillary nerves supplies derivatives of 1st arch

Facial nerve supplies derivatives of 2nd arch

Glossopharyngeal nerve supplies derivatives of 3rd arch
Superior laryngeal nerve (vagus nerve) supplies derivatives of 4th arch
Recurrent laryngeal nerve (vagus nerve) supplies derivatives of 6th arch

Each nerve supplies the mucosa and muscles derived from the arch

Each arch has its own cranial nerve and wherever the muscle cells migrate, they carry their nerve component with them

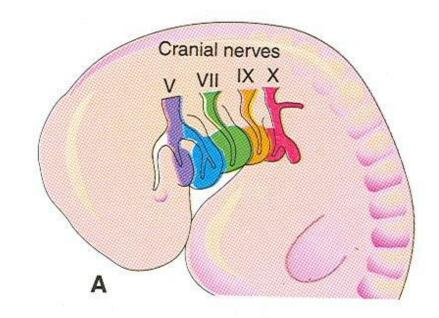

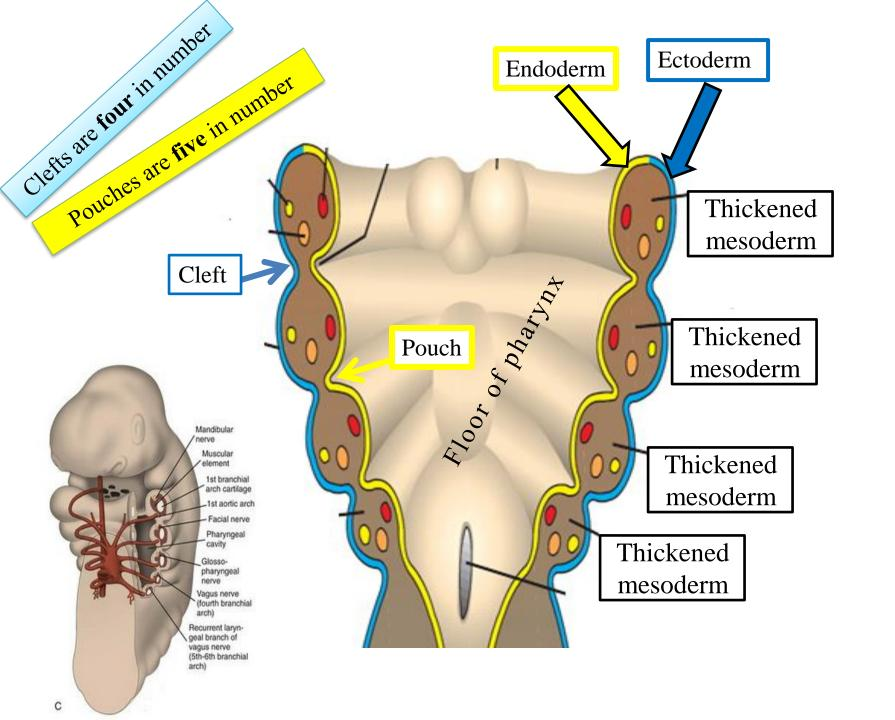

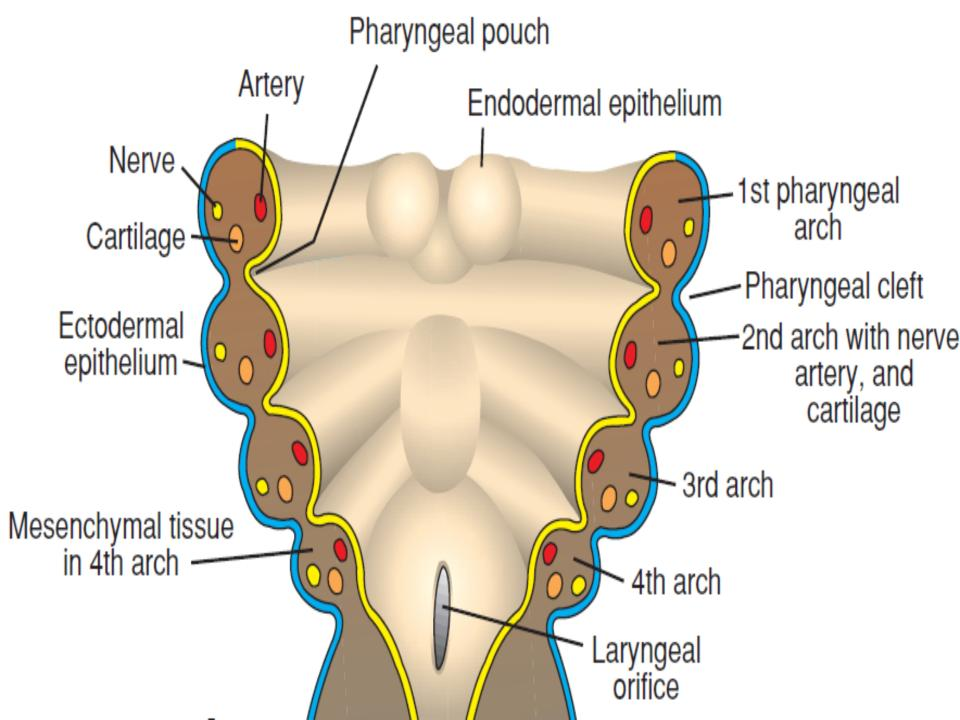

First arch has 2 processes:

- 1- Maxillary process
- 2- Mandibular process

Both processes grow forward

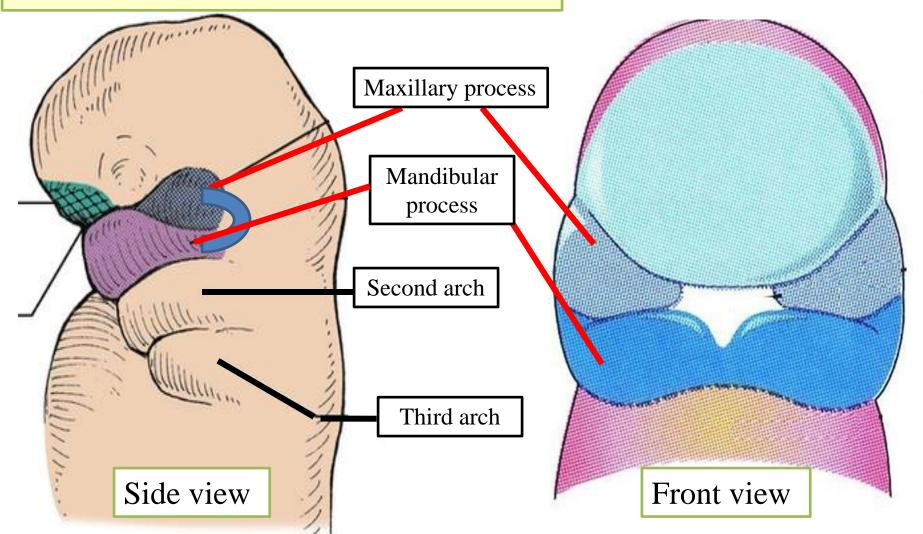

Maxillary process of first arch

Mandibular process of first arch

Second arch

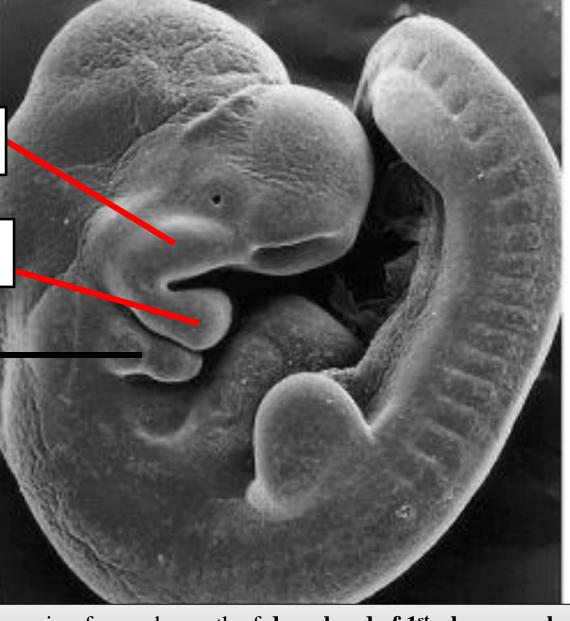

- ✓ Maxillary process is a forward growth of dorsal end of 1st pharyngeal arch
- ✓ Mandibular process is a forward growth of ventral end of 1st pharyngeal arch

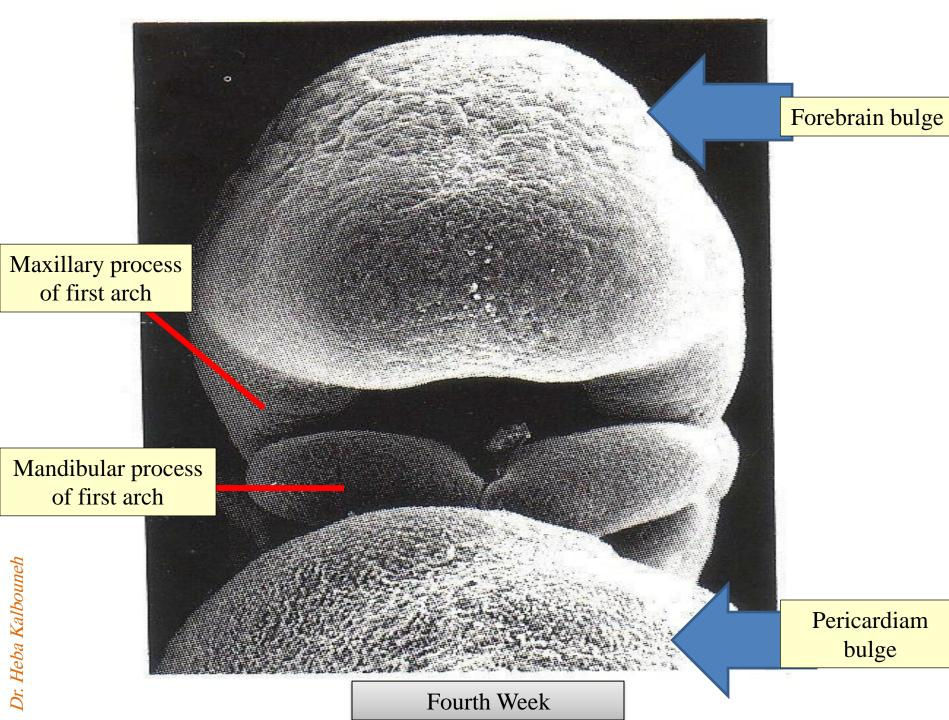

Derivatives of pharyngeal arches

Derivatives of pharyngeal arches

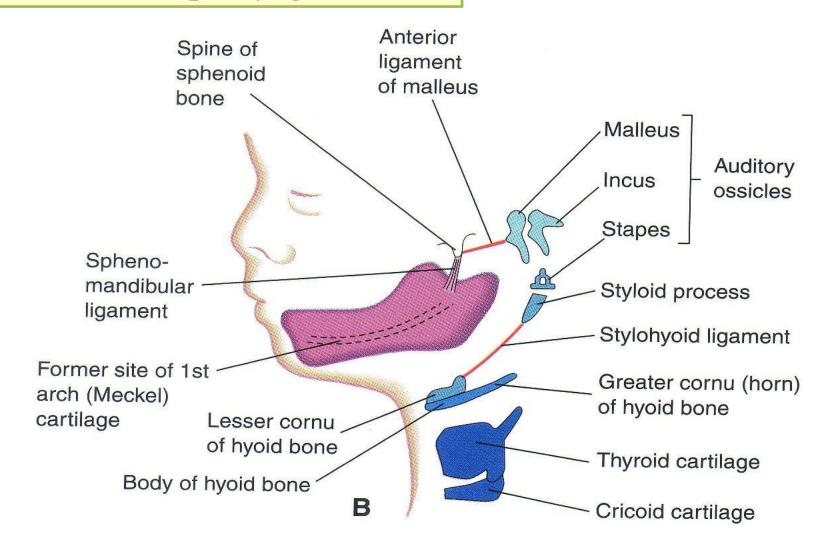

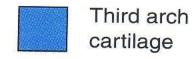

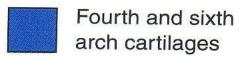

Derivatives of first pharyngeal arch

Maxillary process forms:

- 1. Lower part of temporal bone
 - 2. Zygomatic bone
 - 3. Maxilla



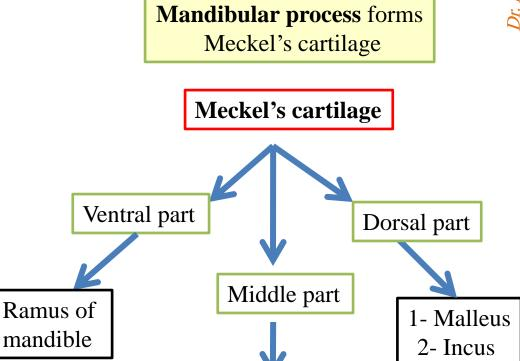

- 1- Anterior ligament of malleus
- 2- Sphenomandibular ligament

N.B The rest of the mandible is formed by intramembranous ossification

Muscles of first pharyngeal arch:

Are the muscles supplied by the **mandibular nerve**:

- 1. Muscles of mastication
- 2. Tensor tympani
- 3. Anterior belly of digastric
- 4. Mylohyoid
- 5. Tensor veli palatini



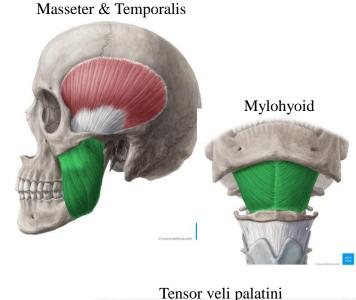

Sid Statement St.

The nerve supply to the muscles of the first arch is provided by the mandibular branch of the trigeminal nerve Since mesenchyme from the first arch also contributes to the dermis of the face, sensory supply to the skin of the face is provided by ophthalmic, maxillary, and mandibular branches of the trigeminal nerve.

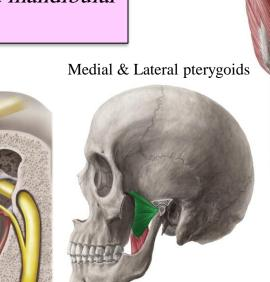

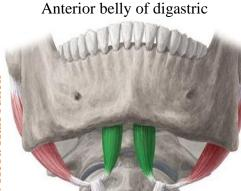

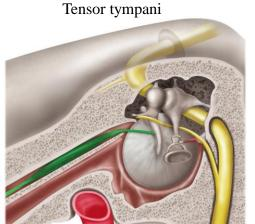

Dr. Heba Kalbouneh

0...

Derivatives of second pharyngeal arch



The cartilage of the **second or hyoid arch** (Reichert's cartilage)

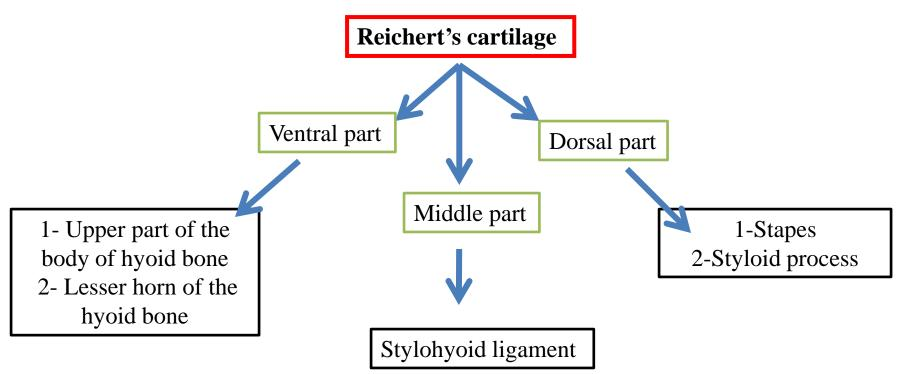

Muscles of second pharyngeal arch:

Are the muscles supplied by the **facial**

nerve:

1-Muscle of facial expression

2- Stapedius

3- Stylohyoid

4-Posterior belly of the digastric

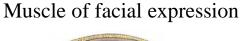

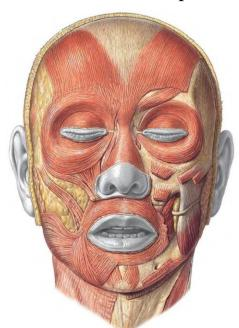



Posterior belly of the digastric

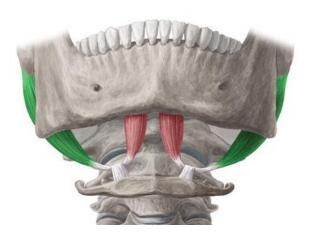

Stapedius

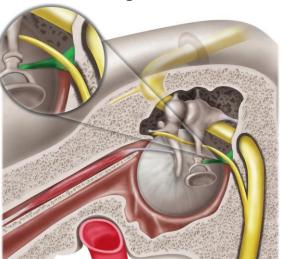

Stylohyoid

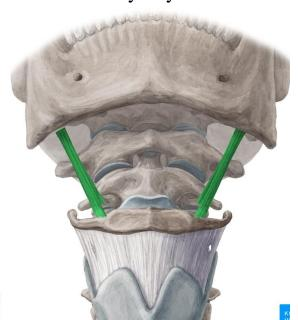



Derivatives of third pharyngeal arch

The cartilage of the third pharyngeal arch produces:
1-Lower part of the body of hyoid
2- Greater horn of hyoid bone

Read only
Digestive system

Muscles of third pharyngeal arch:

Only one muscle supplied by

Glossopharyngeal nerve:

Stylopharyngeus muscle

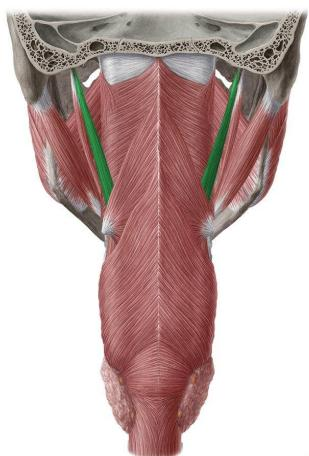

Derivatives of fourth pharyngeal arch

The cartilage of the fourth pharyngeal arch produces: Laryngeal cartilages

Muscles of fourth pharyngeal arch:

Only one muscle (Cricothyroid muscle) Supplied by **Superior laryngeal nerve (vagus)** Read only
Respiratory system

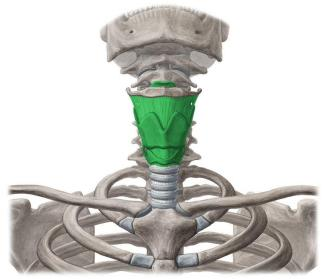



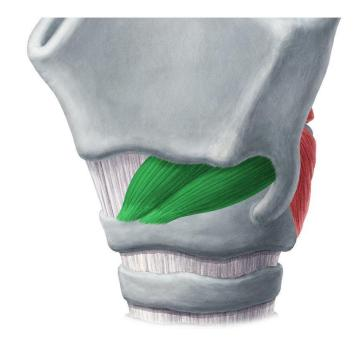

Derivatives of sixth pharyngeal arch

The cartilages of the sixth pharyngeal arch produce: Laryngeal cartilages

Muscles of sixth pharyngeal arch:

All laryngeal muscles (except cricothyroid)
Supplied by Recurrent laryngeal nerve (vagus)

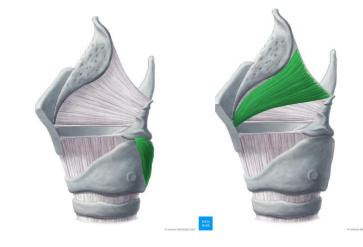

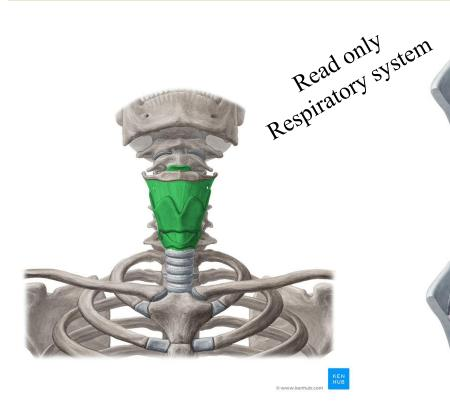



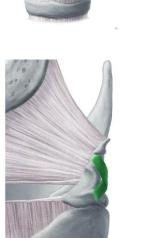

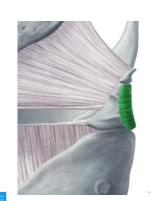

Fate of pharyngeal clefts

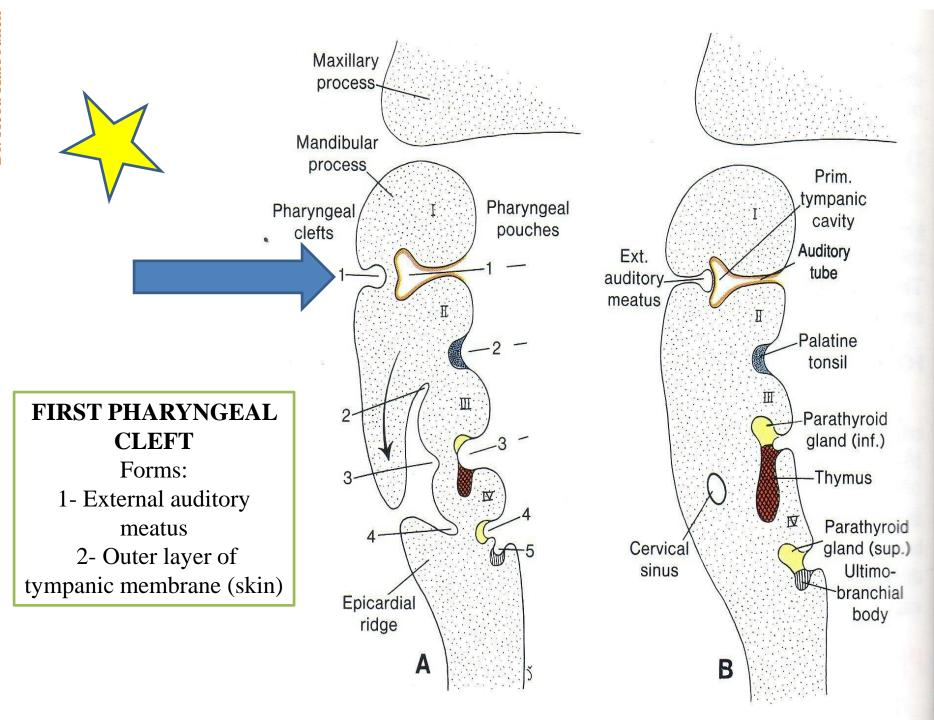



2nd 3rd and 4th PHARYNGEAL CLEFTS

Note the downward growth of 2nd arch

- Downward growth of 2nd arch will cover the other clefts with a space in between called **cervical sinus.**
- Cervical sinus becomes smaller till it is completely obliterated

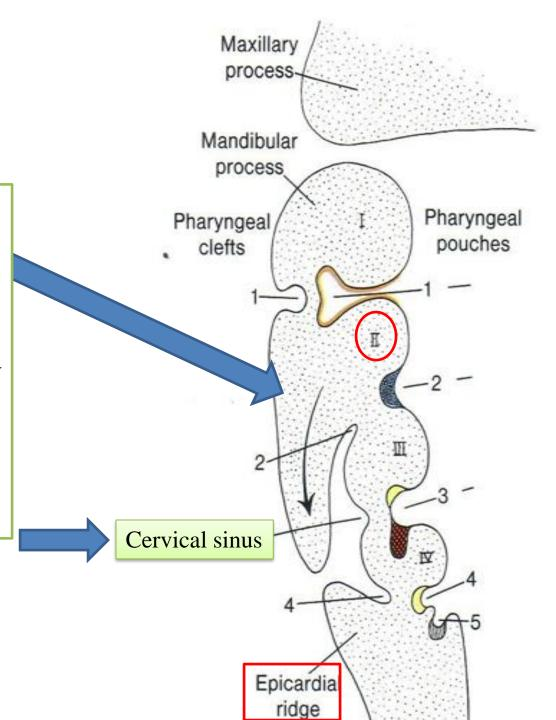



Cervical (branchial) cyst
Remnant of cervical sinus
Can form a fluid filled cyst in the neck

The cervical cyst is usually not visible at birth but becomes evident as it **enlarges** during childhood.

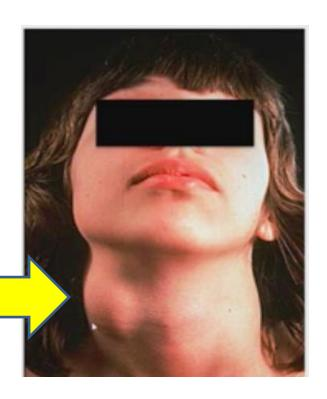



Presents as a slowly enlarging lateral neck mass typically located in the lateral aspect of the neck, arising at any point along the anterior border of the **sternocleidomastoid muscle.** These cysts may intermittently swell, particularly in association with upper respiratory tract infections.

Fate of pharyngeal pouches

Endocrine system

Fate of pharyngeal pouches

| Arch | Ventral part | Dorsal part |
|--------------|---|--|
| First pouch | Occupied by the developing tongue | Inner mucous layer of tympanic membrane, middle ear and Eustachian tube |
| Second pouch | Occupied by the developing tongue | Palatine tonsils |
| Third pouch | Thymus gland | Inferior parathyroid glands |
| Fourth pouch | Unknown | Superior parathyroid glands |
| Fifth pouch | Ultimo-branchial body which forms parafollicular cells in thyroid | glands Only first and second pouches powered in MSC are covered in MSC |

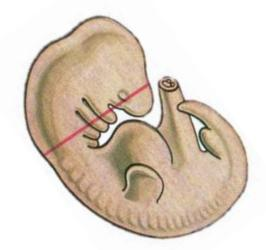

Note that the ventral parts of the pouches form the floor of the pharynx

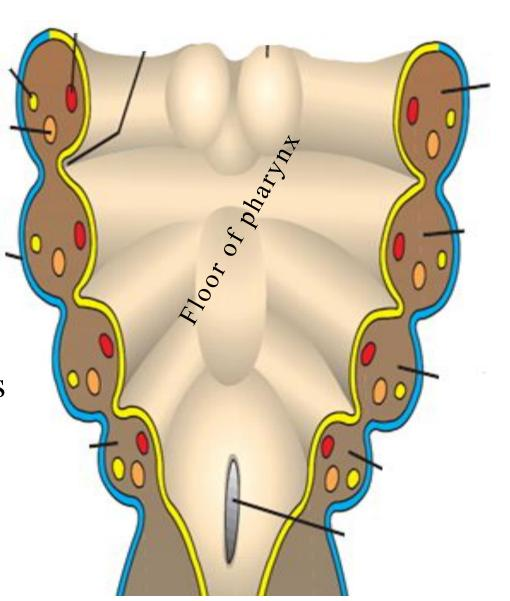





FIRST PHARYNGEAL **POUCH** (Dorsal end)

Forms:

- 1- Inner layer of tympanic membrane (mucous membrane)
 - 2- Middle ear
 - 3- Eustachian tube

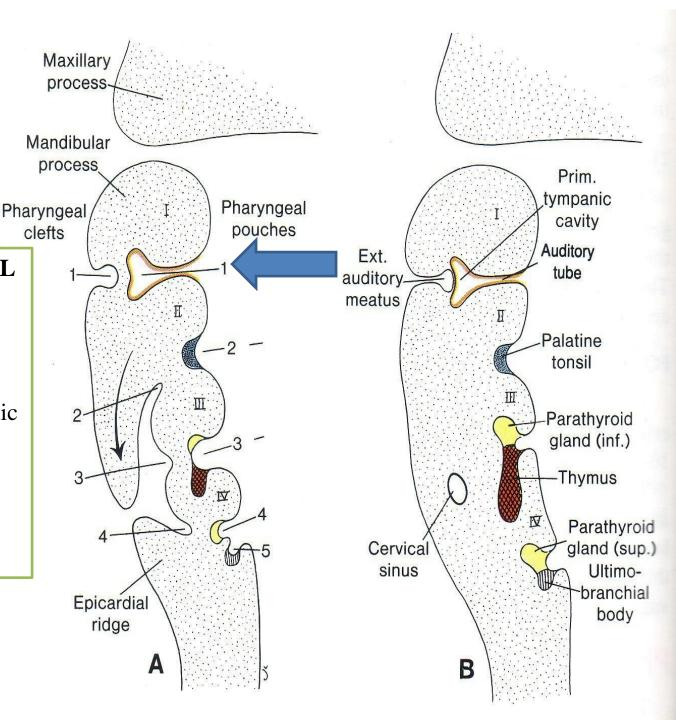



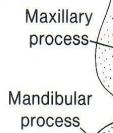

Pharyngeal clefts

SECOND PHARYNGEAL **POUCH**

(Dorsal end)

Forms:

Palatine tonsils

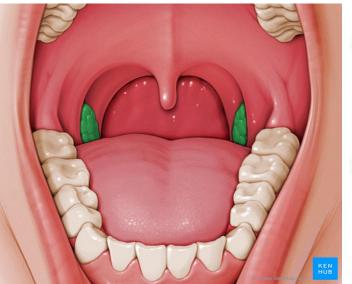

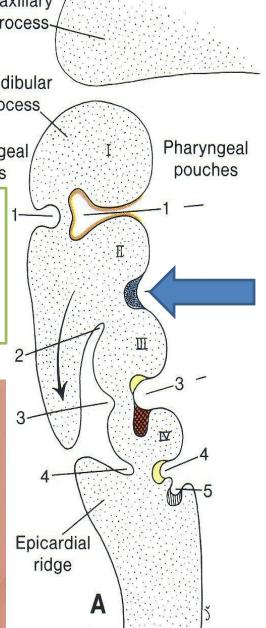

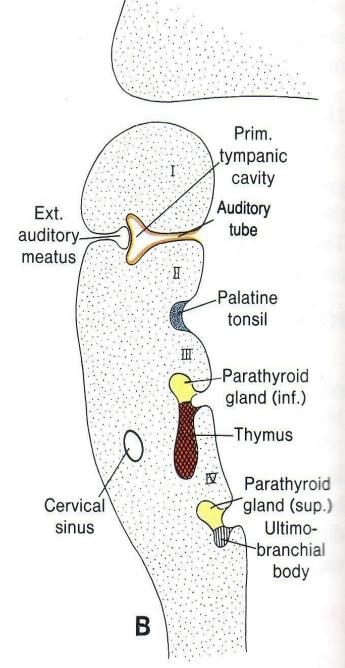

Note: the **ventral ends of the first and second** pharyngeal pouches are occupied by the **developing tongue**

Note: Pre-trematic nerve crosses from one arch to other, e.g. chorda tympani n. (branch of facial n.) supplies anterior 2/3 of tongue (taste sensation).

Note: the mandibular nerve supplies anterior 2/3 of tongue (general sensations)

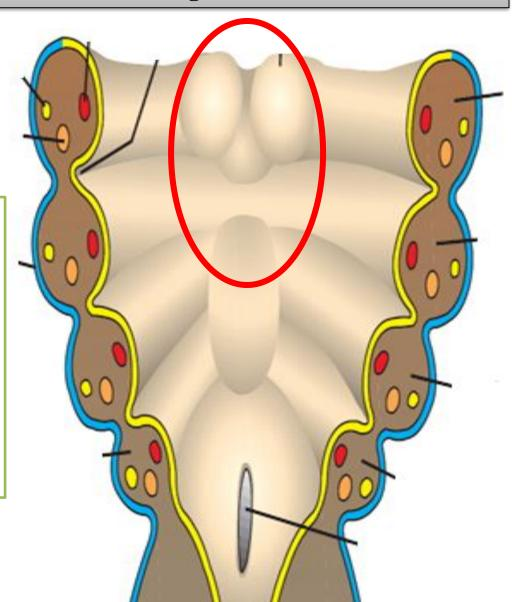

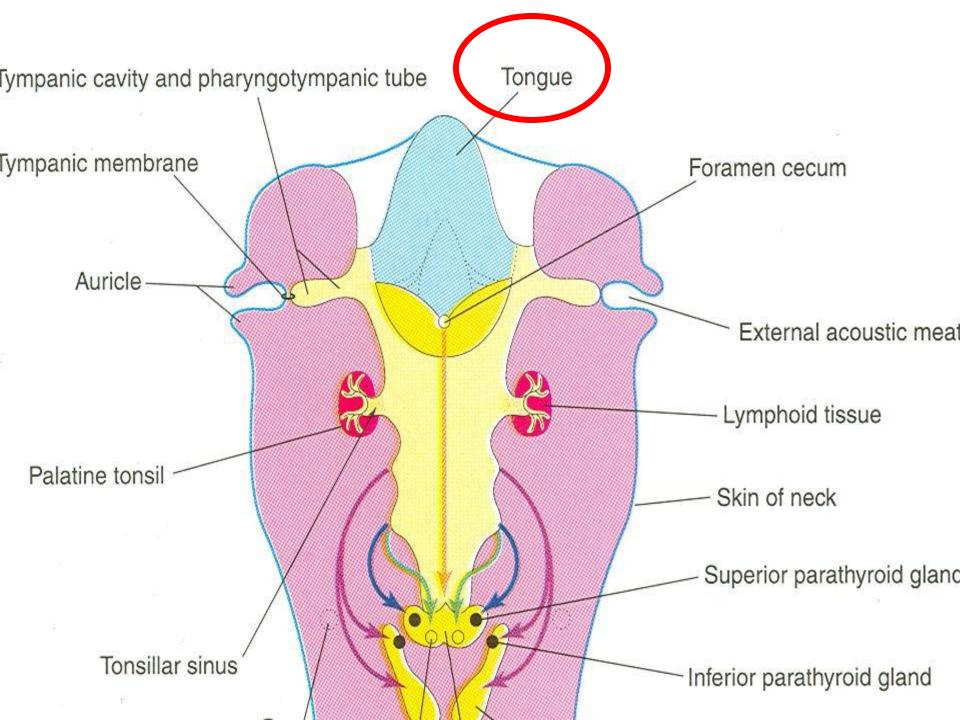

THIRD PHARYNGEAL POUCH Ventral part:

Forms: Thymus

Dorsal part

Forms: Inferior parathyroid gland

Note: The thymus migrates in a caudal and a medial direction, pulling the inferior parathyroid with it

Read only Endocrine system

cavity Auditory Ext. tube auditory meatus Palatine tonsil Parathyroid gland (inf.) -Thymus Parathyroid

Cervical

sinus

Prim.

tympanic

gland (sup.)

Ultimo-

branchial

body

Note:

Postnatal =

Thymus: lies in the thorax behind the sternum

Inferior parathyroid glands: lie on the posterior surface

of thyroid gland

Read only Endocrine system

FOURTH PHARYNGEAL POUCH Ventral part:

Unknown

Dorsal part

Forms:

Superior parathyroid gland

Note:

Superior parathyroid glands: lie on the

posterior surface of thyroid gland

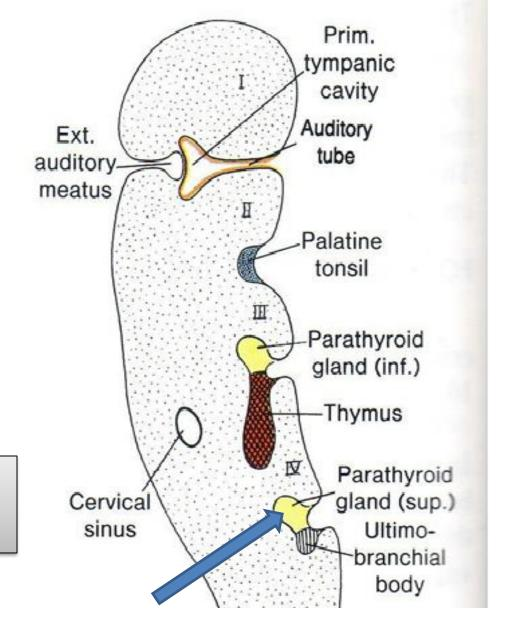

Read only Endocrine system

FIFTH PHARYNGEAL POUCH

Forms

Ultimobranchial body:

Is incorporated into the thyroid gland.

Cells of the ultimobranchial body give rise to the parafollicular, or C cells of the thyroid gland

Note:

The thyroid tissue is made up of two types of cells: follicular cells and parafollicular cells.

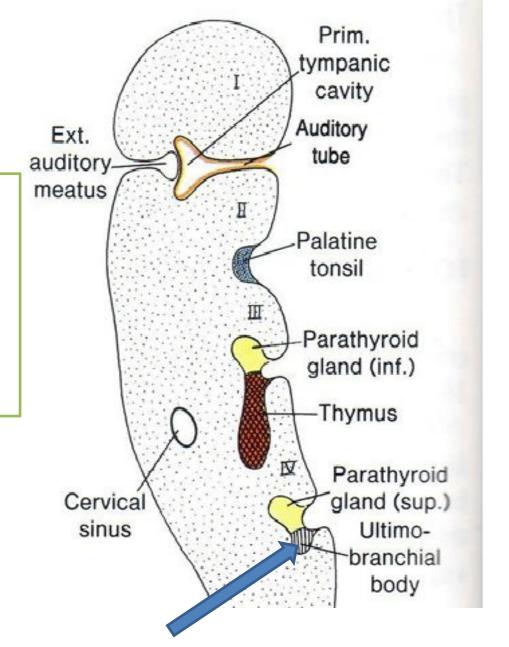

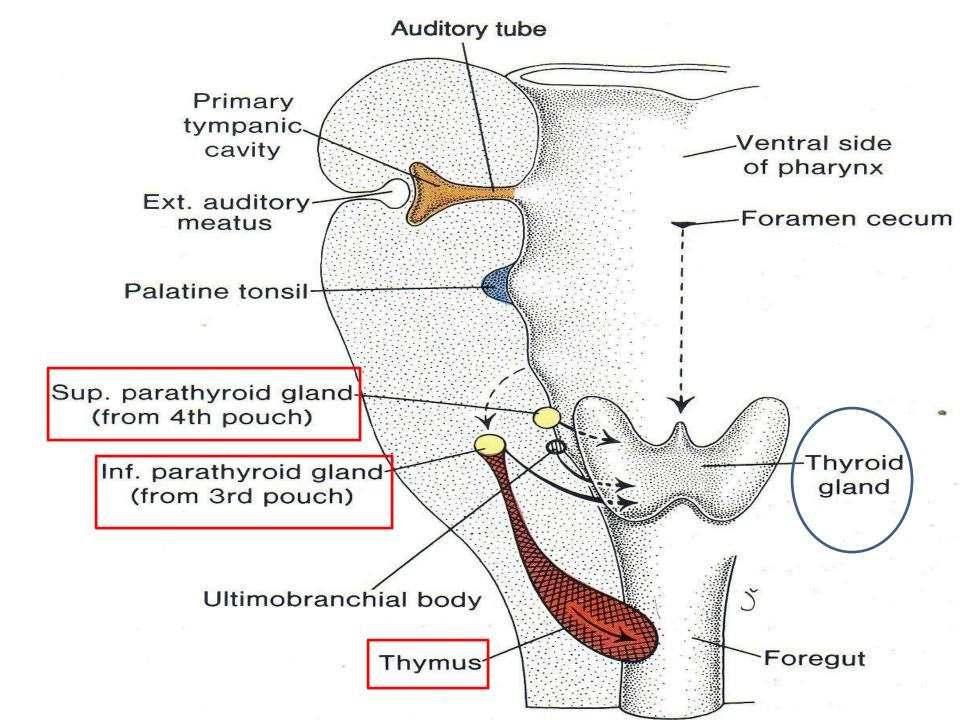

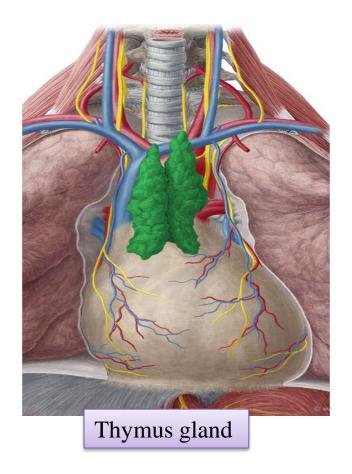

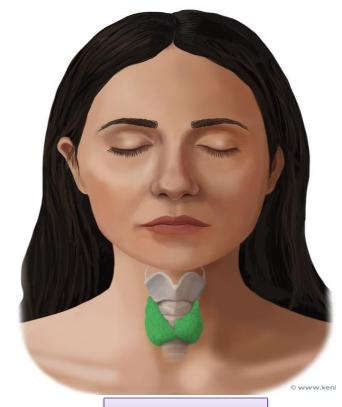

Thyroid gland

Read only Endocrine system

Congenital Anomalies

- 1- Ectopic thymus: in the neck
- 2- Ectopic parathyroid: especially the inferior parathyroid (in thorax)
- 3- Cervical cyst

