

# PATHOLOGY OF HEMATOLYMPHOID SYSTEM NON-NEOPLASTIC WBC DISORDERS



Dr. Tariq Aladily

Professor

Department of Pathology

The University of Jordan

[tnaladily@ju.edu.jo](mailto:tnaladily@ju.edu.jo)



School of Medicine

# WHITE BLOOD CELL DISORDERS

- Disorders include deficiency (leukopenia) and proliferation
- Leukocytosis: increased number of WBC in peripheral blood (any cause). If benign, it is called reactive leukocytosis
- Leukemia: increased number of WBC in peripheral blood secondary to neoplastic disease
- Leukocytosis is more common than leukopenia
- Reactive leukocytosis is more common than leukemia



# NEUTROPENIA/ AGRANULOCYTOSIS

- Patients become susceptible to infections (namely bacterial and fungal)
- If neutrophil count drops below 500 cells/uL → spontaneous infection
- Decreased production: aplastic anemia, myelophthisic anemia, myelodysplastic syndrome, advanced megaloblastic anemia, chemotherapy, drugs (anti-epileptic, anti-hyperthyroidism)
- Increased destruction: immune mediated, splenomegaly, overwhelming bacterial, fungal or rickettsial infections



# REACTIVE LEUKOCYTOSIS

- Neutrophilia: infections, inflammation (necrosis)
- Lymphocytosis: viral infections, Bordetella pertussis infection, chronic infections (TB, brucellosis)
- Monocytosis: chronic infections, rheumatologic diseases, inflammatory bowel disease
- Eosinophilia: asthma, allergic diseases, drug sensitivity, parasitic infections, Hodgkin lymphoma
- Basophilia: rare, seen in myeloproliferative neoplasms





# REACTIVE LYMPHADENITIS

- Antigenic stimulation in lymph nodes
- Causes lymph node enlargement (lymphadenopathy)
- Can be localized or generalized



# ACUTE NON-SPECIFIC LYMPHADENITIS

- Swollen, enlarged and painful lymph nodes
- Overlying skin is red and may develop a sinus tract
- The germinal centers in the lymph node are enlarged, infiltrated by neutrophils. With severe infection, liquefactive necrosis develop and may enlarge to form an abscess.



# CHRONIC NON-SPECIFIC LYMPHADENITIS

- Chronic enlargement of lymph node, painless
- Follicular hyperplasia: chronic proliferation of B-lymphocytes, seen in rheumatologic diseases, toxoplasmosis and HIV infection
- Paracortical hyperplasia: proliferation of T-lymphocytes, seen in viral infections (example EBV), after vaccination and drug reaction
- Sinus histiocytosis: proliferation of macrophages in lymph node sinuses, seen in adjacent cancer







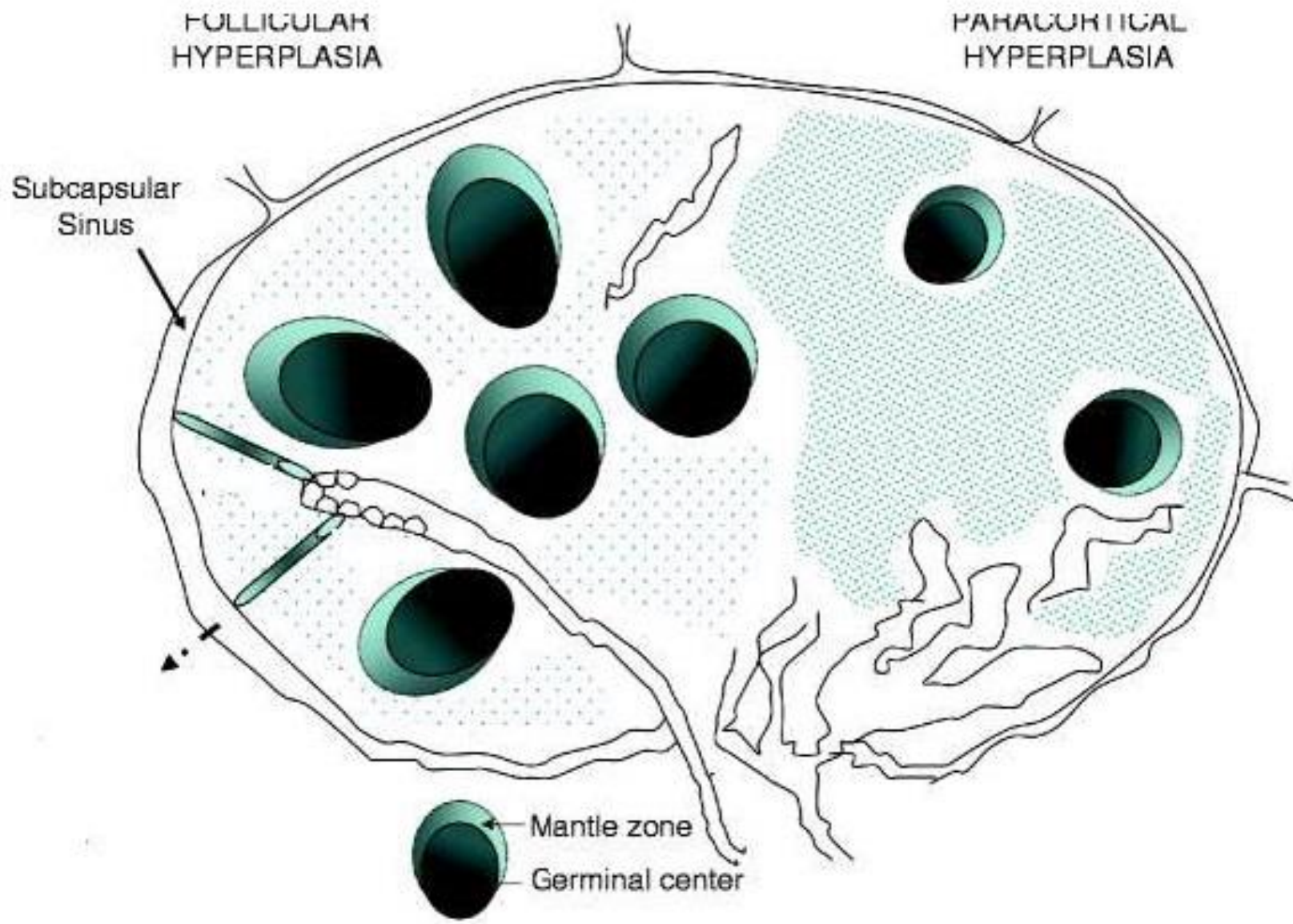

# CAT-SCRATCH DISEASE

- *Bartonella henselae*
- Transmitted from cats (bite, scratch, infected saliva)
- Most commonly in children
- Causes acute lymphadenitis in neck/axilla area
- Symptoms appear after two weeks of infection
- Bacteria causes liquefactive necrosis and necrotizing granulomas in lymph nodes
- Mostly self-limited in 2-4 months, rarely can disseminate into visceral organs



# HEMOPHAGOCYTIC LYMPHOHISTIOCYTOSIS

- HLH is uncommon disease
- Viral infection or other inflammatory agents activate macrophages (histiocytes) throughout body to engulf normal blood cells and their precursors in bone marrow
- Patients have defective genes related to the function of cytotoxic T-cells and natural killer cells, thus they are engaged with their target (virus-infected cells) for a long period and release excess interferon- $\gamma$  that activates macrophages
- Activated macrophages release TNF and IL-6 that causes systemic symptoms of inflammation (systemic inflammatory response syndrome “SIRS”)





# HLH-TYPES

- 1) Infants and young children
- Homozygous defects in gene PRF1 that encodes perforin
- An essential enzyme in cytotoxic T-lymphocytes and natural killer cells



# HLH-TYPES

- 2) Adolescents and adults
- X-linked lymphoproliferative disorder (males)
- Defective Signaling lymphocyte activation molecule (SLAM)-associated protein
- Inefficient killing of EBV-infected B-lymphocyte







# HLH-TYPES

- 3) May be associated with systemic inflammatory disorders such as rheumatologic diseases
- Patients have heterozygous genetic defects in genes required for cytotoxic T-cells



# HLH-TYPES

- 4) T-cell lymphomas
- Malignant T-cells produce aberrant cytokines leading to dysregulation of normal cytotoxic T-cells



# SYMPTOMS

- Fever, splenomegaly and pancytopenia
- High ferritin
- High triglyceridemia
- High serum IL-2
- Low level of blood cytotoxic T-cells and natural killer cells
- BM: numerous macrophages engulfing RBCs, platelets and granulocytes

