

# BLOOD AND LYMPHATIC SYSTEM

## HEMOLYTIC ANEMIA

Dr. Tariq Aladily

Associate Professor

Department of Pathology

The University of Jordan

[tnaladily@ju.edu.jo](mailto:tnaladily@ju.edu.jo)



- RBC life span < 120 days
- Hypoxia triggers release of erythropoietin
- Erythroid hyperplasia in bone marrow
- Peripheral blood reticulocytosis
- Extramedullary hematopoiesis in severe cases
- Hemoglobin is released in from damaged RBCs
- Serum haptoglobin: decreased (binds free Hg) in both intra and extravascular hemolysis



# CLASSIFICATION

- Main site of hemolysis:
  - 1) Extravascular: occurs primarily in spleen (RBCs have abnormal shape or coated with antibodies, removed by macrophages, patients have jaundice, pigmented gall bladder stones, splenomegaly)
  - 2) Intravascular: inside blood stream (sudden release of Hg, patients have hemoglobinemia, hemoglobinuria, hemosiderinuria, iron deficiency)
- According to cause of hemolysis
  - Extracorporeal (extrinsic factor) vs intracorporeal



# G6PD DEFICIENCY

- X-linked inheritance
- Glucose 6-phosphate dehydrogenase deficiency
- Reduced production of glutathione, important for cell protection against harmful oxidants



# TRIGGERS OF HEMOLYSIS

- Infection
- Certain drugs: sulfonamides, nitrofurantoin, large dose of aspirin, vitamin K, primaquine
- Fava beans
- In all, large amount of oxidants are generated, G6PD cannot neutralize them, causing hemoglobin denaturation and precipitate (Heinz bodies), damaging cell membrane and massive hemolysis of RBCs, 2-3 days after trigger
- Other cells lose deformability and partially phagocytosed inside spleen (bite cells)





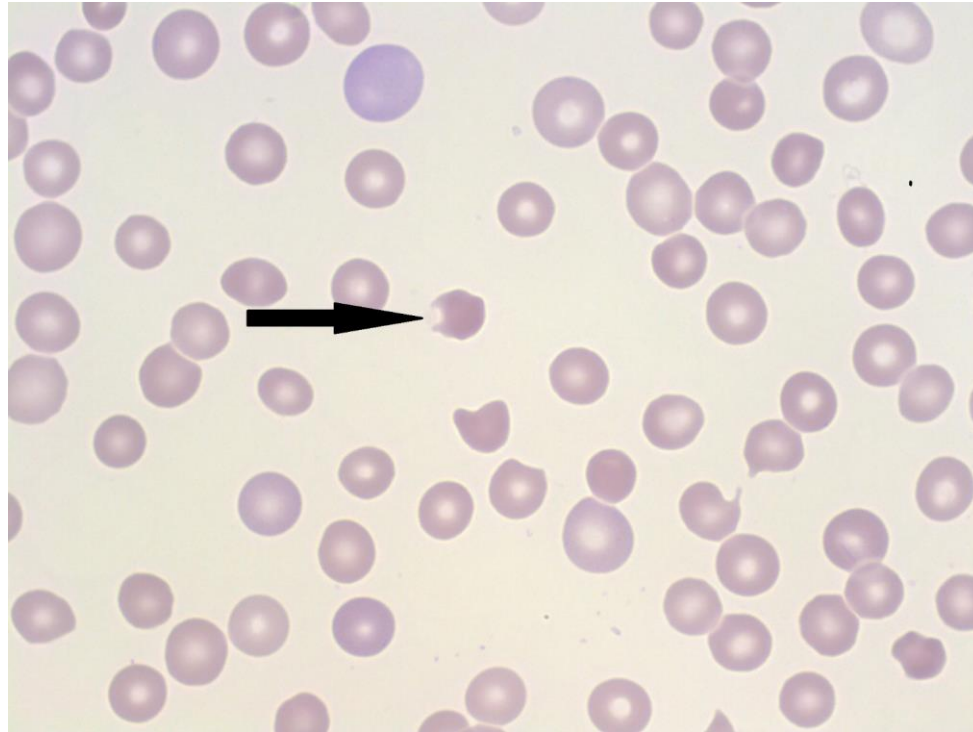

- Bite cells: appears are indented defect in part of cell membrane of RBCs





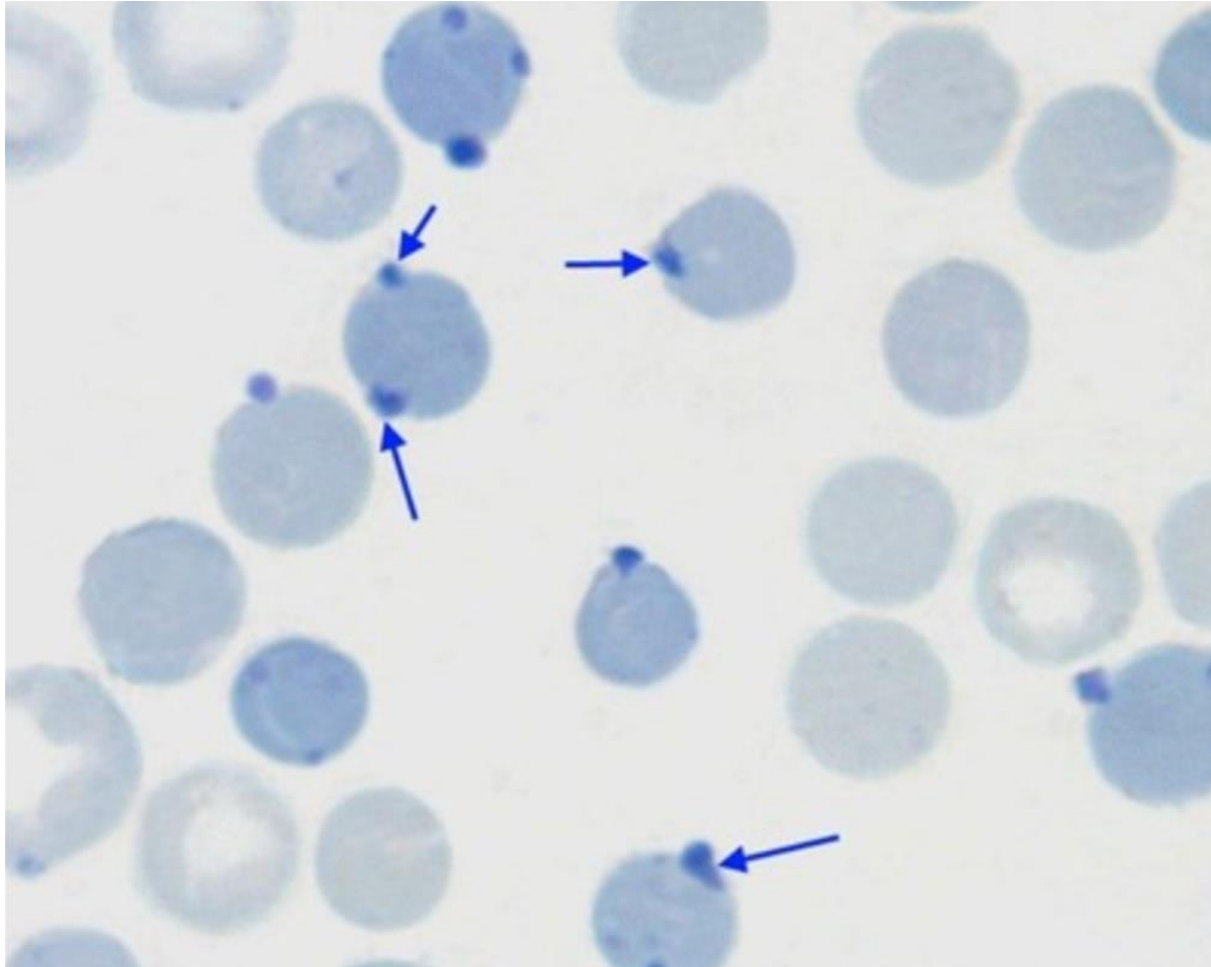

- Supravital special stain highlights Heinz bodies as membrane-bound, dark spots representing condensed and denatured Hg



# CLINICAL TYPES

- Symptoms of intravascular hemolysis
- G 6PD-A type: modest decrease in amount of G 6PD, bone marrow compensate by producing new RBCs
- G6PD-Mediterranean: qualitative defect of enzyme (low function), more severe symptoms
- Females: can have symptoms if random inactivation affects the normal X-chromosome





# IMMUNE HEMOLYTIC ANEMIA

- The presence of auto-antibody against RBC membrane protein
- These antibodies are detected by Coombs test
- Direct Coombs test: RBCs of patient are incubated with antibodies that target normal human antibodies (RBCs will agglutinate)
- Indirect Coombs test: patients serum is added to “test RBCs” that have certain surface proteins (identify the type of antigen)



# WARM TYPE

- High affinity auto-antibody (mostly IgG type)
- Binding occurs in core circulation (37°C)
- Removed by macrophages in spleen
- spherocytes develop, then destroyed by spleen (extravascular hemolysis)
- 60% are idiopathic, 25% associated with systemic lupus erythematosus, 15% by drugs ( $\alpha$ -methyldopa, penicillin)
- Severity of anemia is variable, most patients have mild chronic anemia and splenomegaly



# COLD TYPE

- Low-affinity autoantibody (IgM)
- Binding occur in peripheral areas of body ( $<30^{\circ}\text{C}$ )
- After IgM binding, few C3b and C3d molecules bind RBCs
- When RBCs return to core circulation, IgM dissociates, but C3b stays, identified by splenic macrophages and removed
- IgM binds 5 RBCs, thus creating in vivo agglutination, might block small capillaries in fingers and toes causing Raynaud phenomenon
- Transient forms of cold-IHA occur in recovery of infections by mycoplasma pneumonia and infectious mononucleosis (mild, self-limited)
- Chronic persistent form occur in B-cell lymphoma or idiopathic





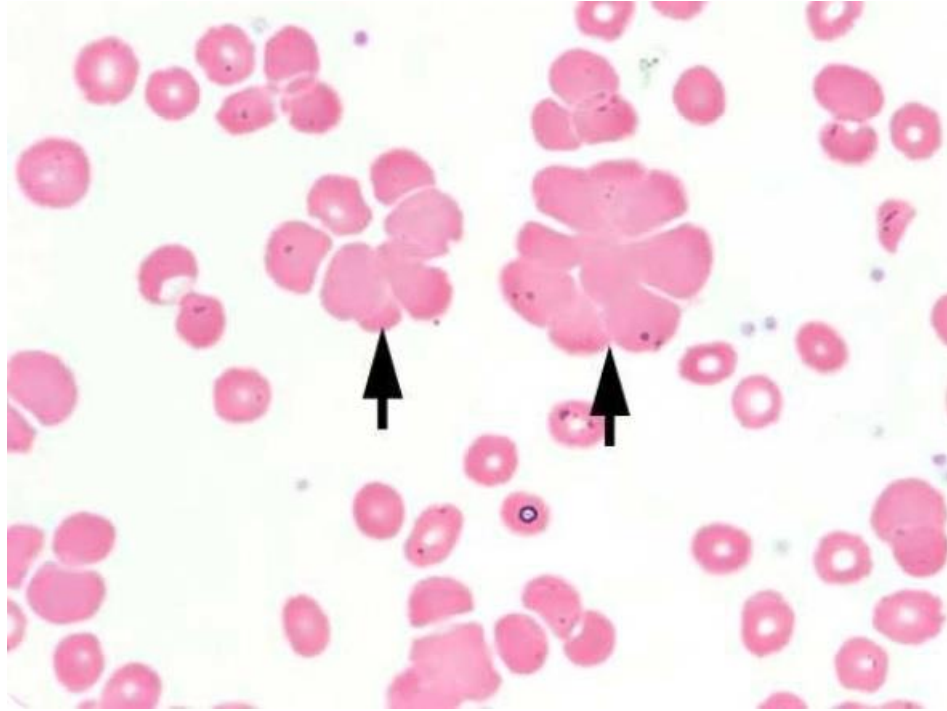

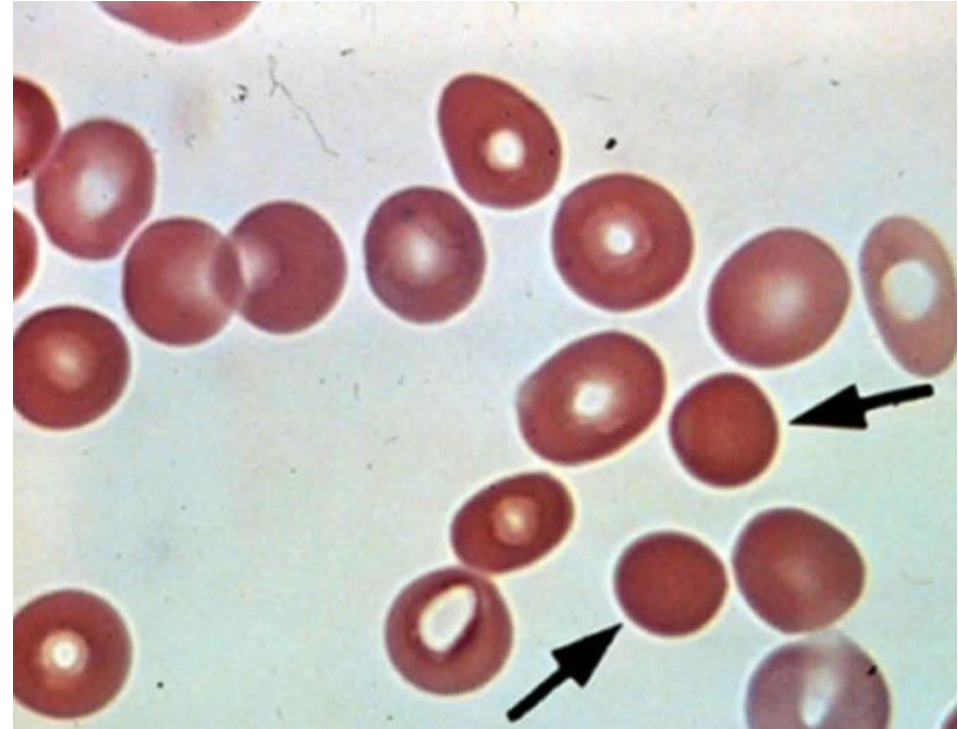

- Left: RBC agglutination: RBC clumps in different directions
- Right: spherocytes appear as small, round hyperchromatic RBC



# HEREDITARY SPHEROCYTOSI

- Autosomal Dominant, sometimes recessive
- Mutation is RBC cell membrane skeleton
- Most commonly affects ankyrin, band 3 or spectrin
- Cell membrane becomes unstable, keeps losing parts of it as the RBC age
- Little amount of cytoplasm is lost
- With decreasing surface area, the RBC loses its normal biconcave morphology and becomes a smaller sphere





# PATHOGENESIS

- Spherocytes are nondeformable
- Entrapped in small vessels in spleen, engulfed by histiocytes and destroyed (extravascular hemolysis)
- If spleen is removed, spherocytes persist in peripheral blood, thus, anemia is corrected
- The degree of anemia is variable (depends on the type of mutation)
- Some patients are asymptomatic, while others might have severe hemolysis



# LABORATORY FINDINGS

- Appearance of spherocytes in peripheral blood
- Spherocytes have a smaller size (low MCV)
- Little cytoplasm is lost, normal amount of Hg (normal MCH)
- MCHC is increased
- Spherocytes show increased fragility when put in hypotonic solution (increased osmotic fragility)



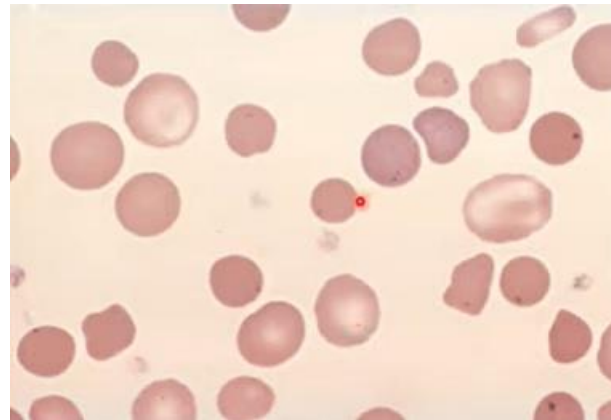

# PAROXYSMAL NOCTURNAL HEMOGLOBINUREA

- Rare, acquired disease
- Mutation in PIGA gene, results in deficiency in phosphatidylinositol glycan (PIG), a structural protein on cell membrane that anchors many other proteins
- Mutation occurs in bone marrow stem cell (leukocytes, RBCs and platelets are all affected)



# PATHOGENESIS

- Complement system: circulating proteins that are part of immune system. They are activated (C5b-C9) and attack cell membrane to create pores, causing lysis
- Blood cells protect themselves by membrane proteins CD55 and CD59, that are normally attached to PIG
- In PNH: RBCs, and to a lesser degree WBCs and platelets, are spontaneously lysed inside blood
- During sleep,  $\uparrow$ CO<sub>2</sub>,  $\downarrow$  blood PH, more active complement system, more hemolysis
- Thrombosis is common





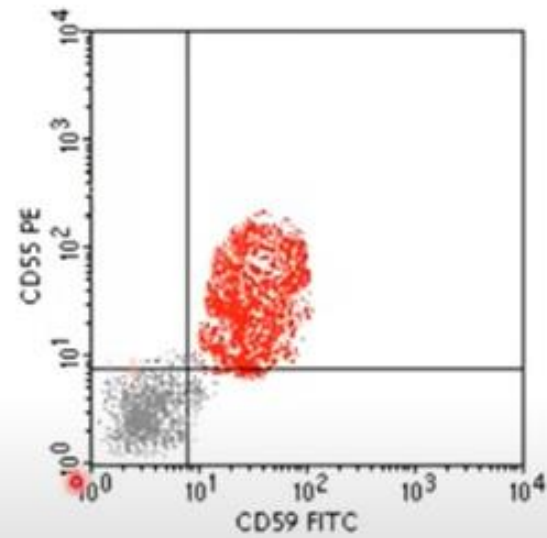

- Flow cytometry study: the red population shows expression of CD55 and CD59, while the gray one is negative for both (PNH clone)



# TRAUMATIC HEMOLYSIS

- Direct physical force, or turbulence causing lysis of RBCs
- Prosthetic heart valves
- Repetitive physical pounding (marathon, boxing, marching)
- Disseminated thrombi (microangiopathic hemolytic anemia)
- Hallmark of traumatic hemolysis: schistocytes

