* Diaphragm



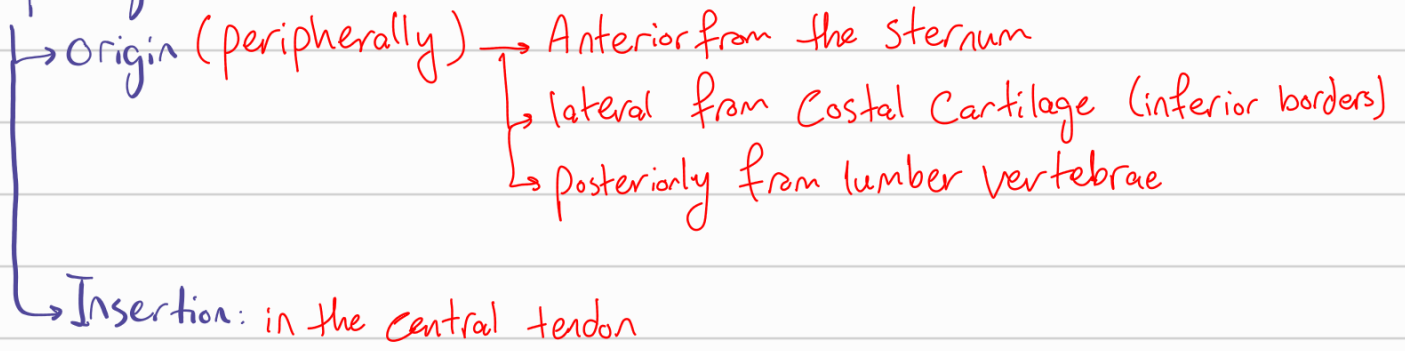

* it has 2 Cobula

دورت کتبہ بس ما لیت الہا منی
 شکلا من کسین، لکؤر

* the Diaphragm has 3 main orifices & other minor orifices



& we have minor orifices



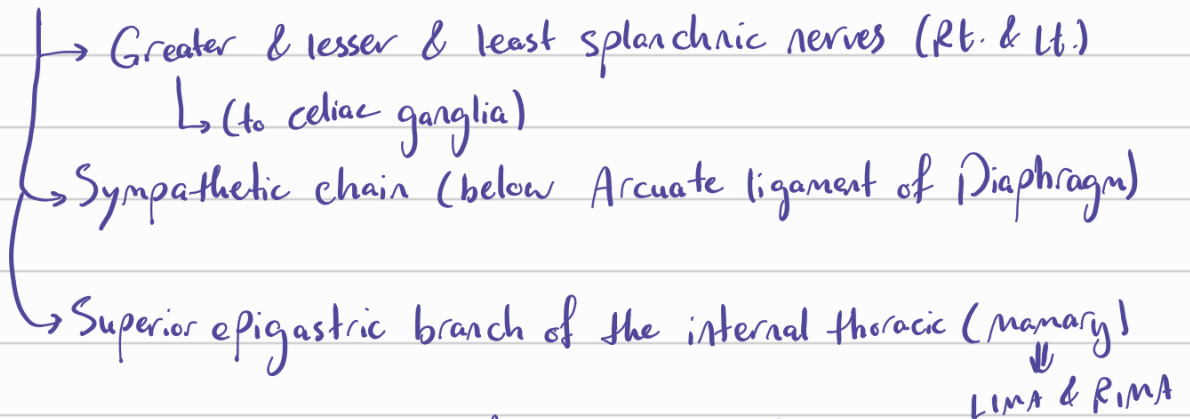

* the innervation by phrenic nerve & it has minor opening



* لا تنسوا تدعوا لاجواننا في ادلب وعزة والسودان